3. ANS screw

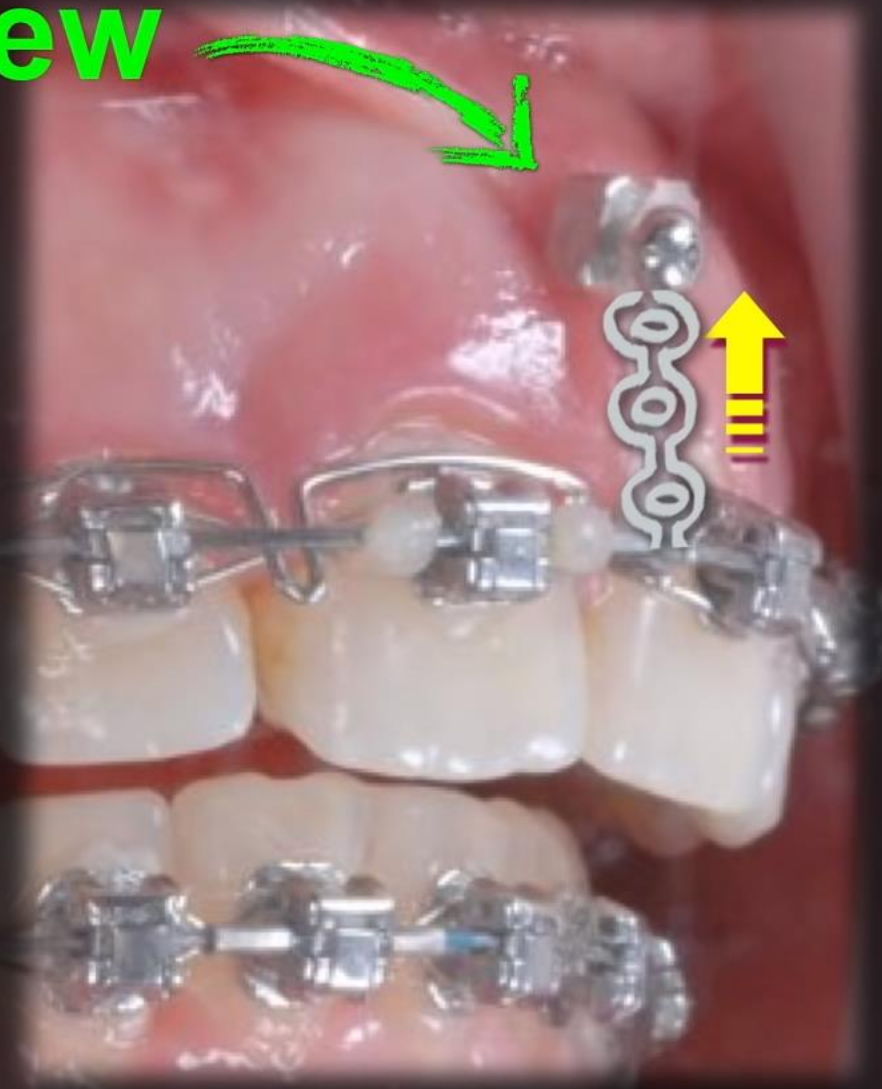

ANS: Anterior Nasal Spine



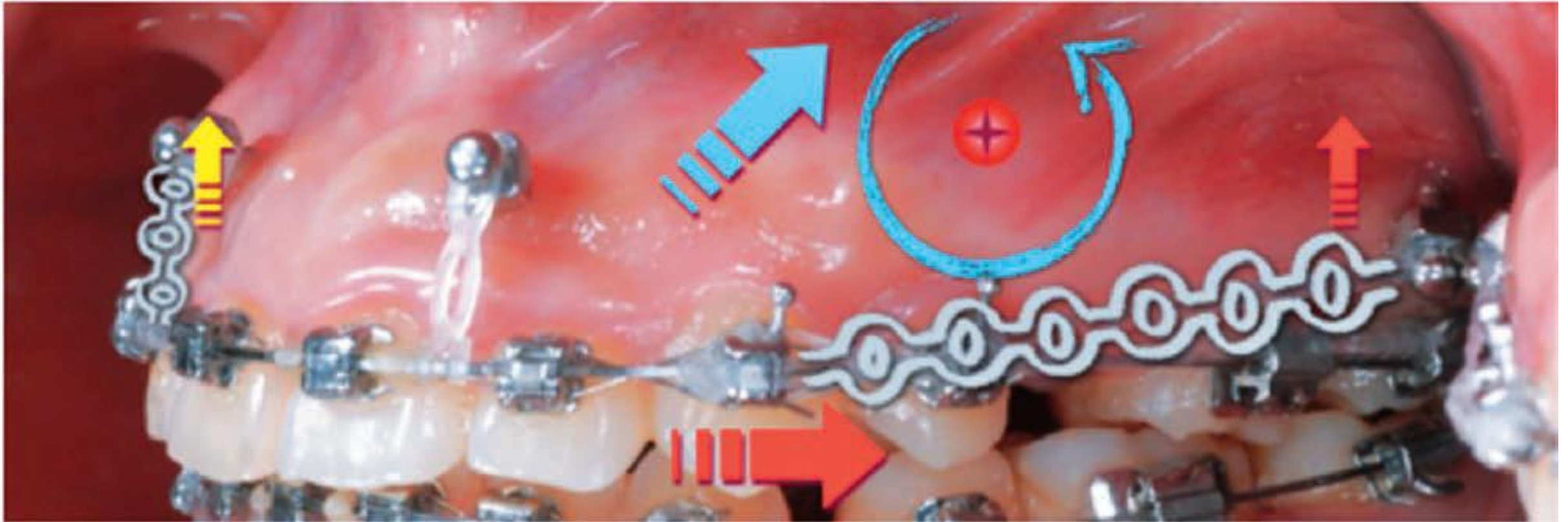

Chang et al. 2017





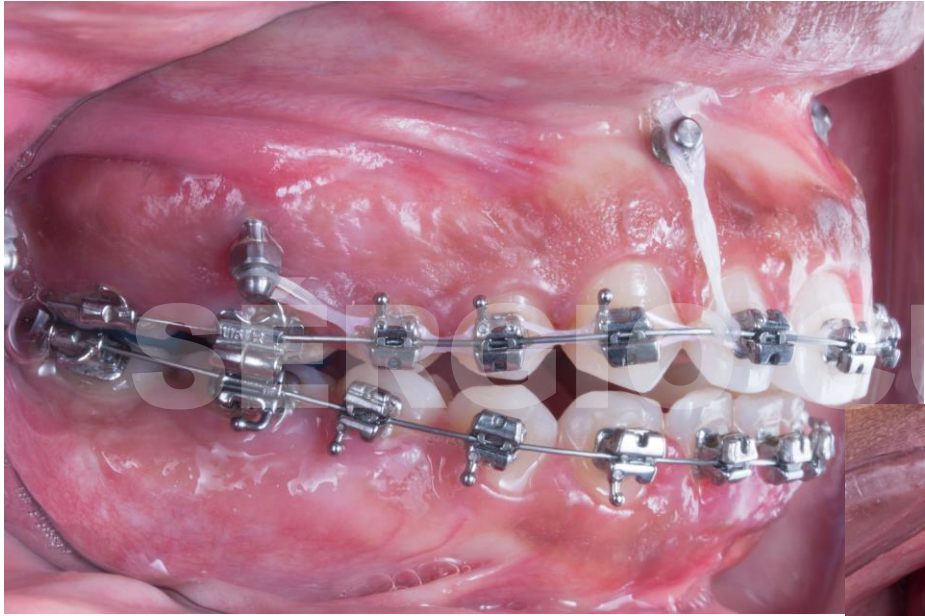

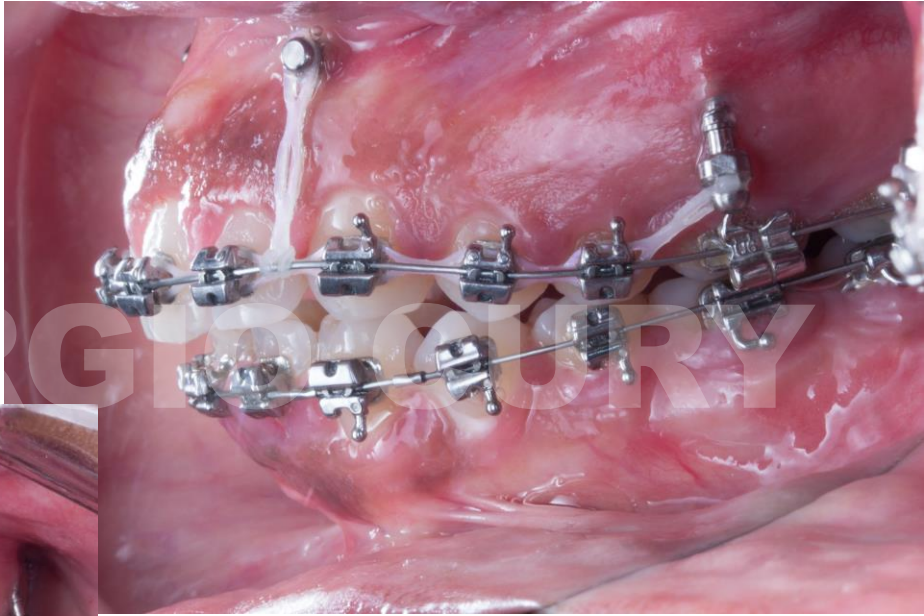

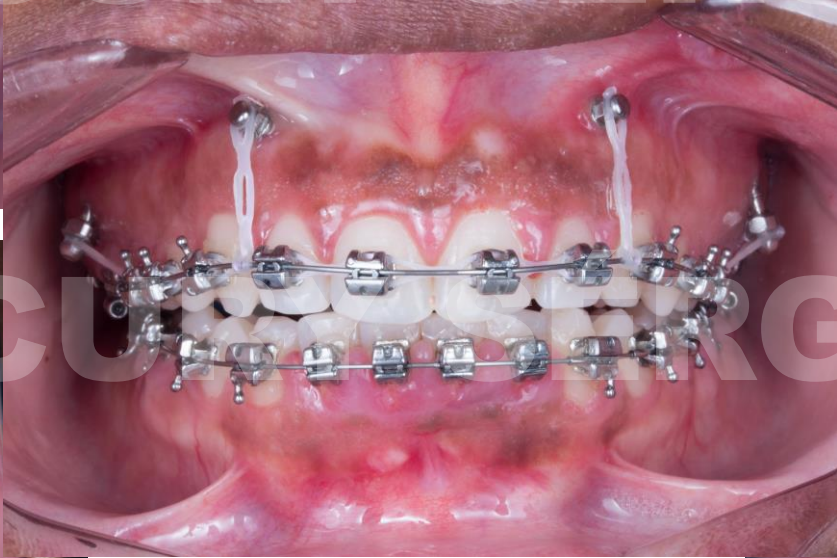

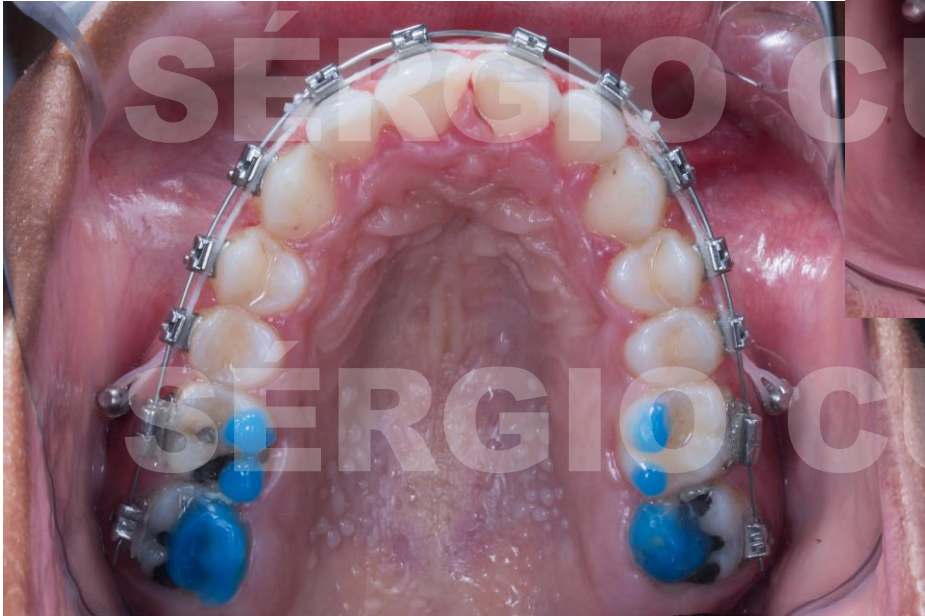

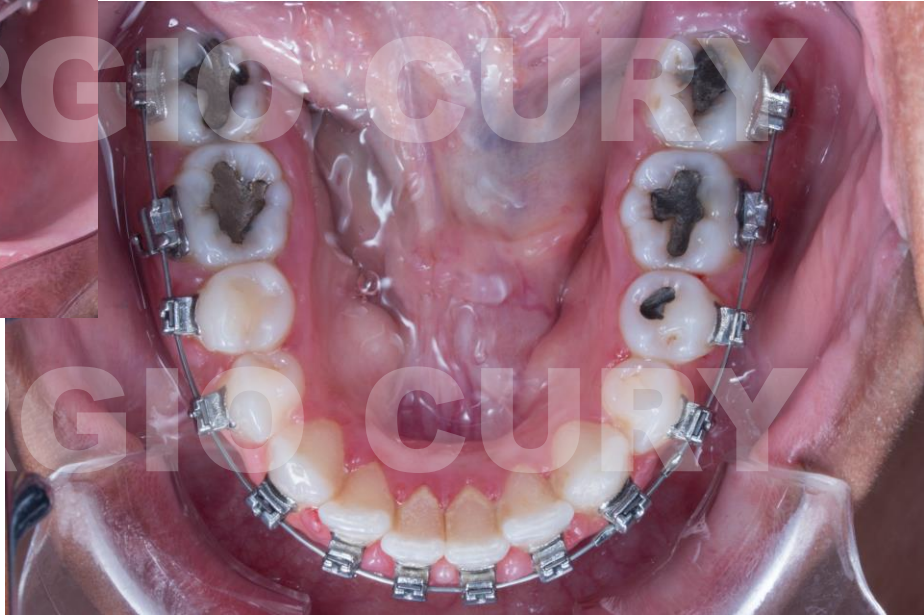

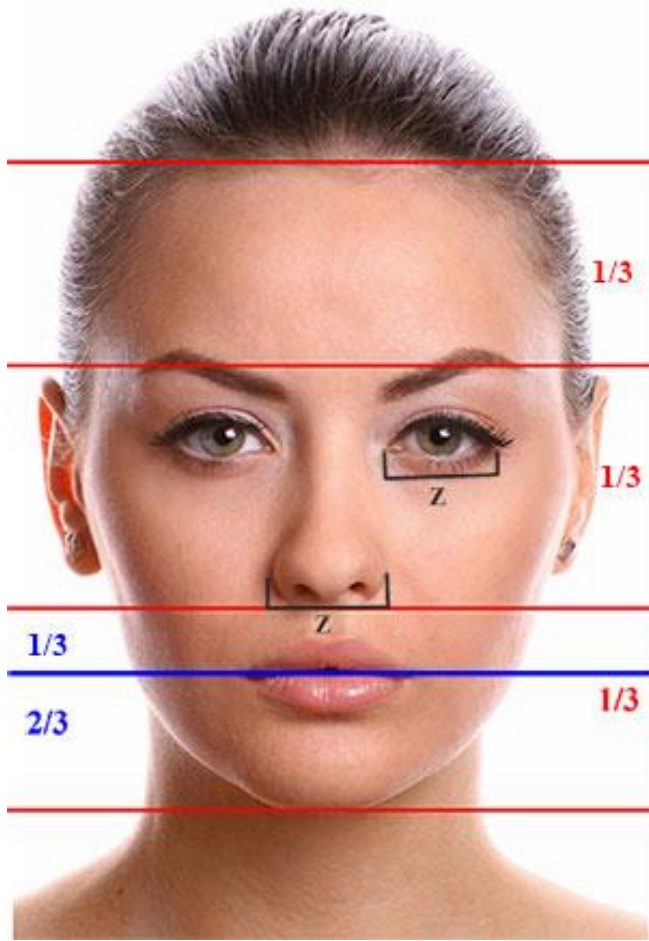

Tipos de
inclinação do
Plano
Oclusal

